

# Os Occipitale:

Cranium'un alt arka kısmında yer alır.

Squama Occipitalis (2yüz)

Pars basilaris

Pars lateralis

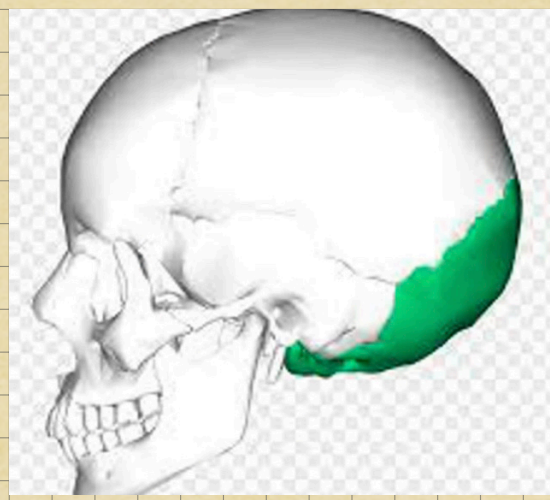

Arka

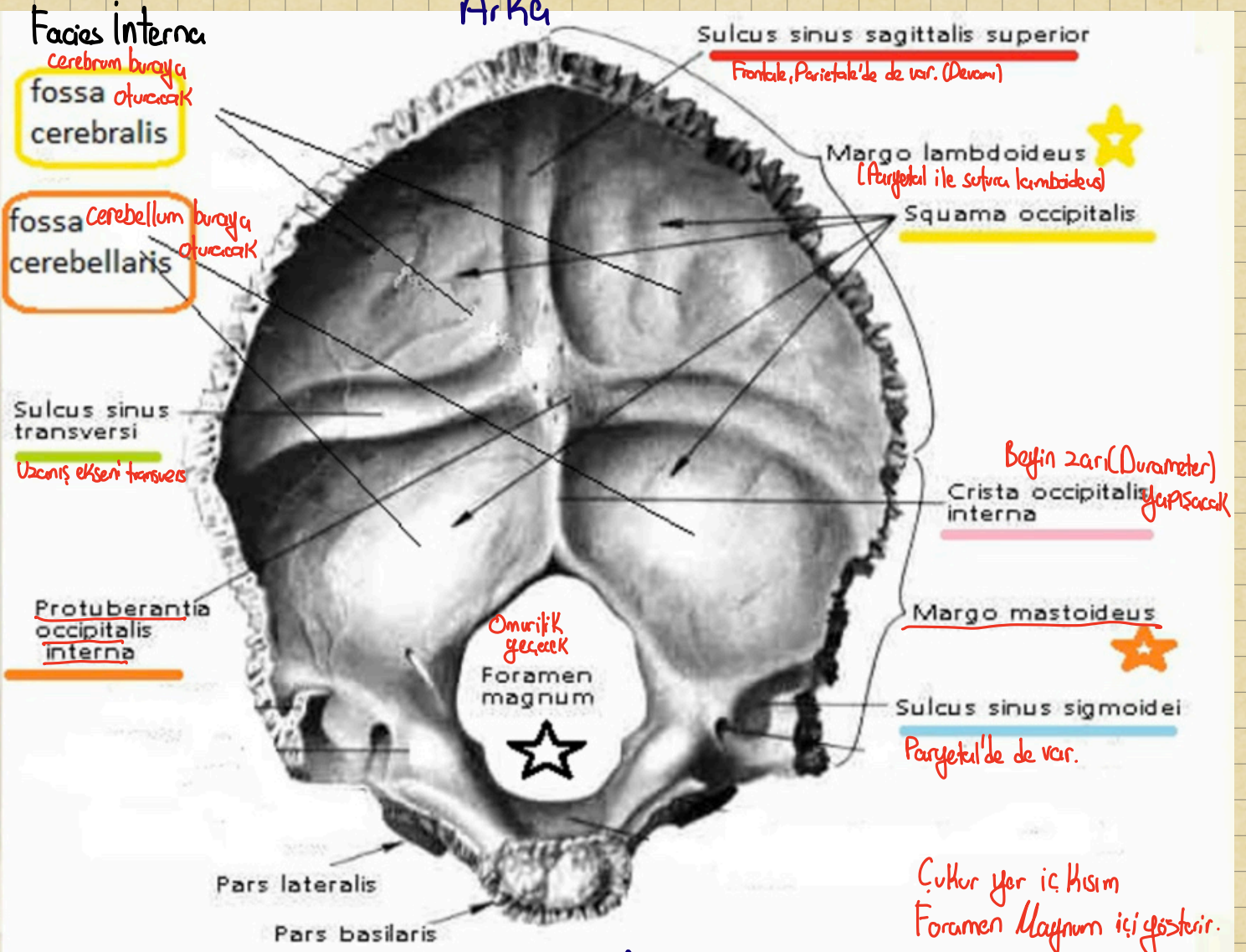

Ön taraf

# Facies Externa



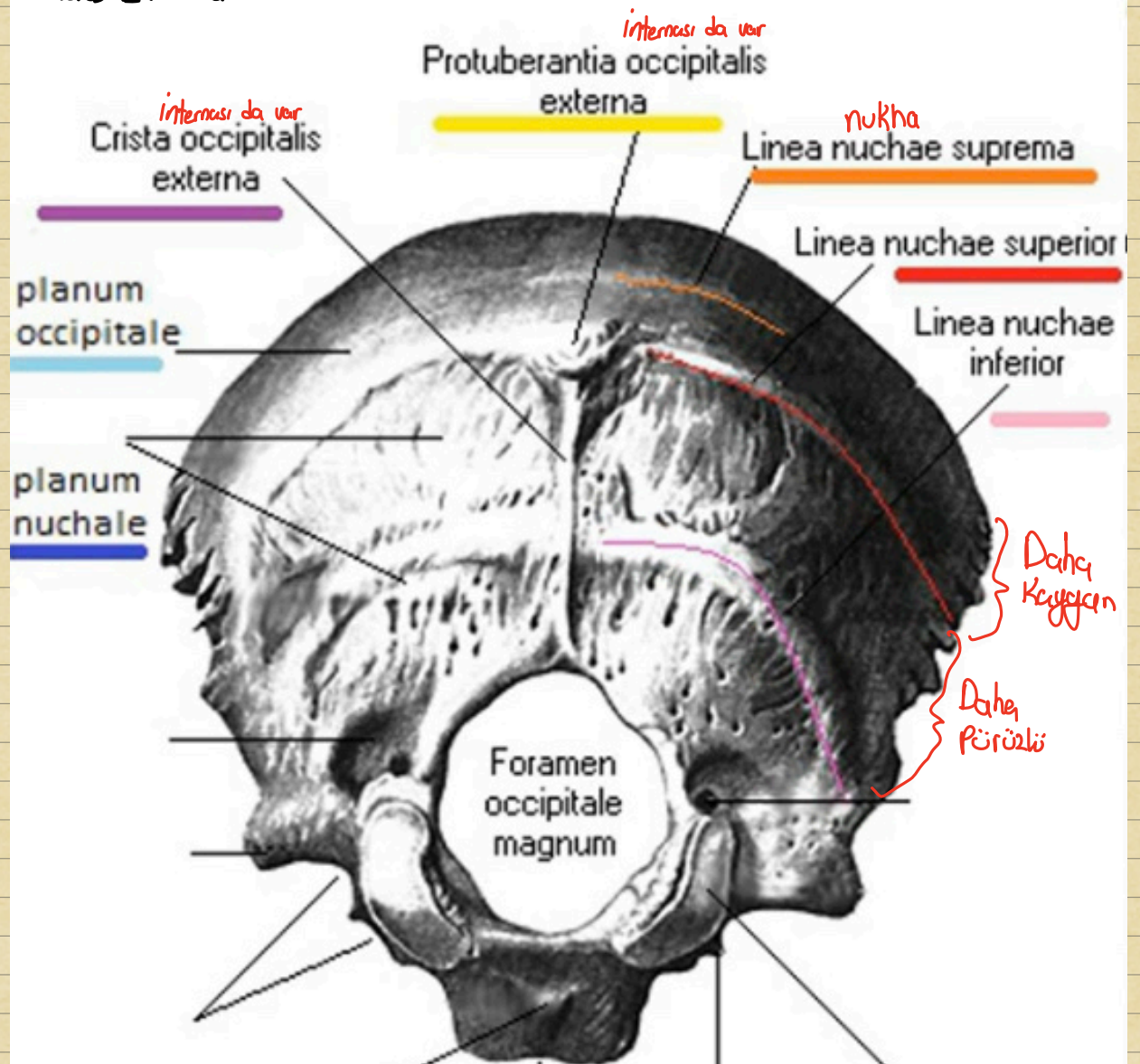

Pars basilaris  
(üst yüz) *Klivos clivus*

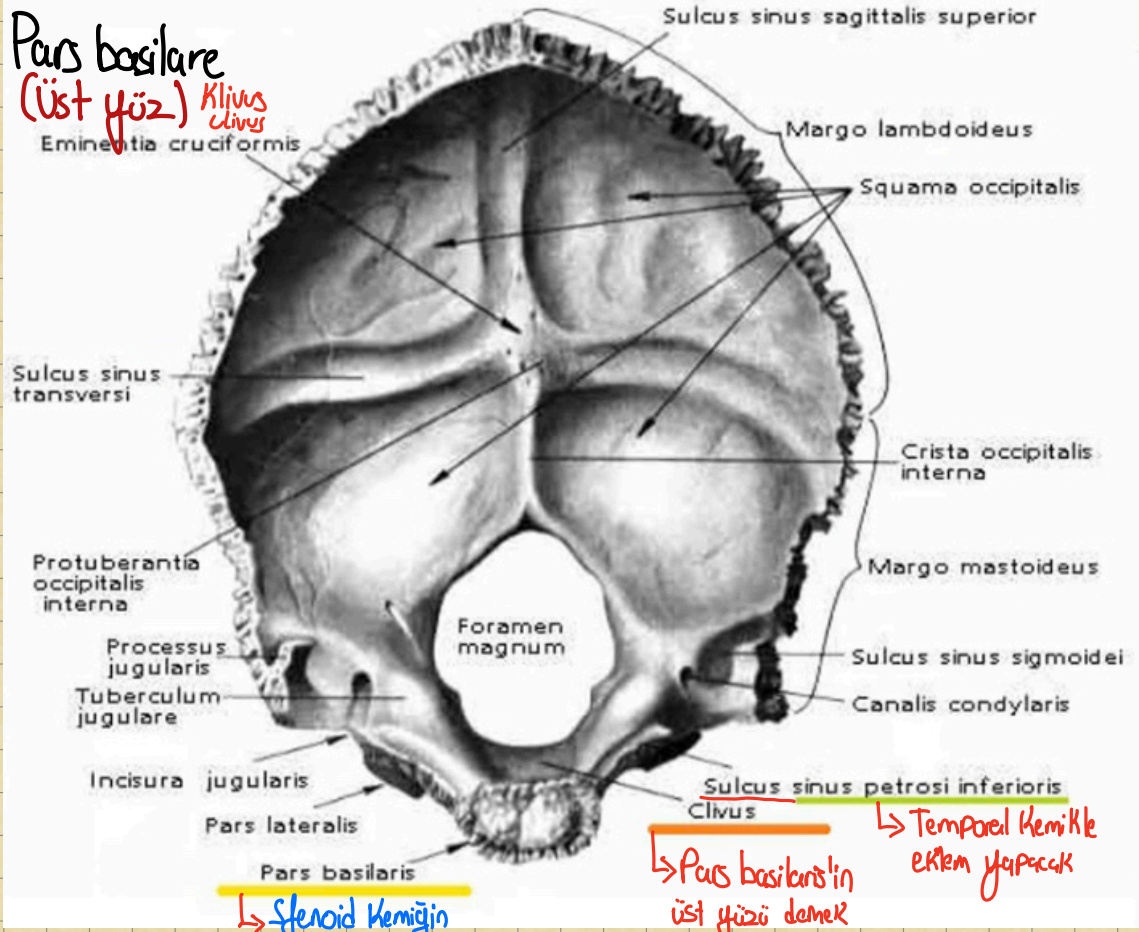

↳ Sfenoid kemiğin gövdesiyle eklem yapacak

↳ Pars basilaris'in üst yüzü demek

↳ Temporel kemikle eklem yapacak





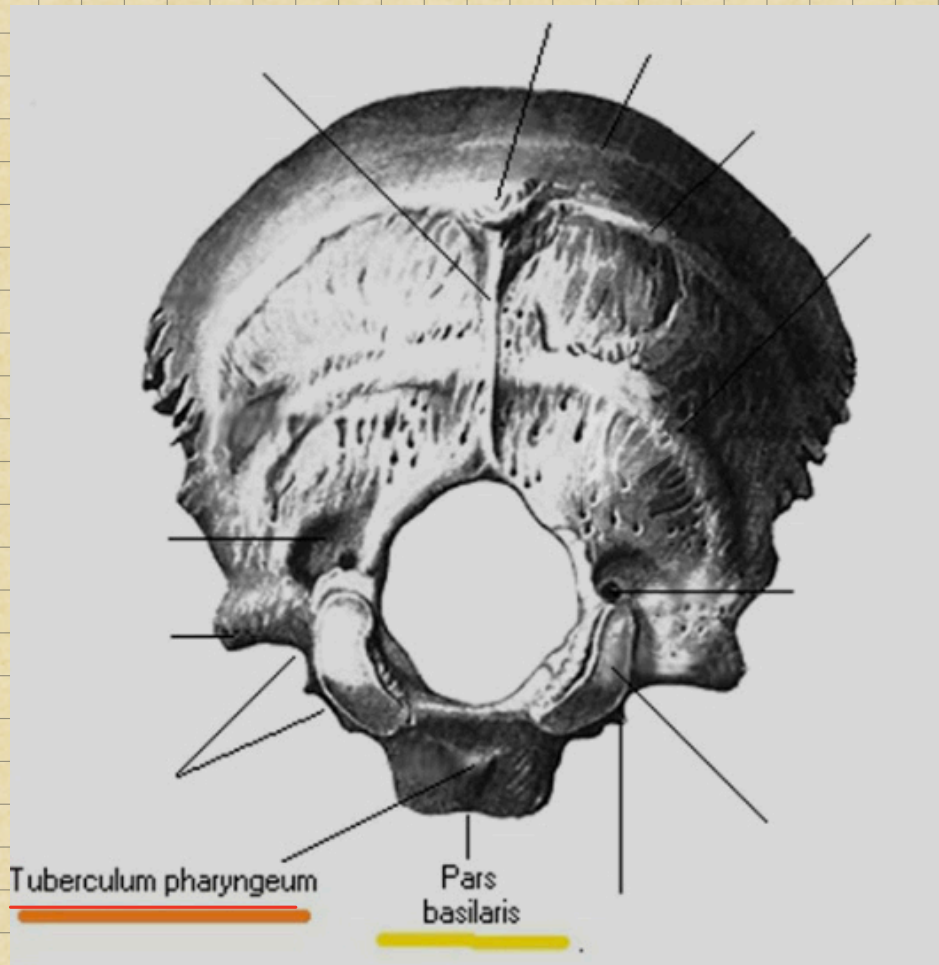

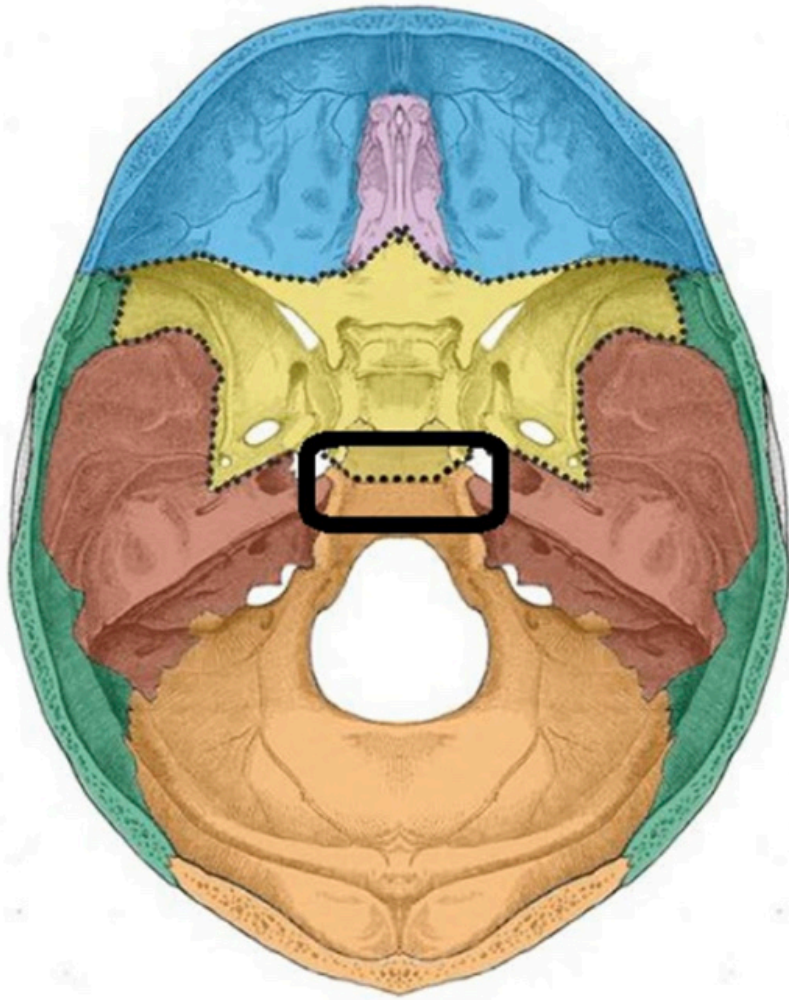

- Frontal
- Ethmoid
- Sphenoid
- Temporal
- Parietal
- Occipital
- Zygomatic

EKlem

# Pars lateralis <sup>16</sup>

